

Fig. 1

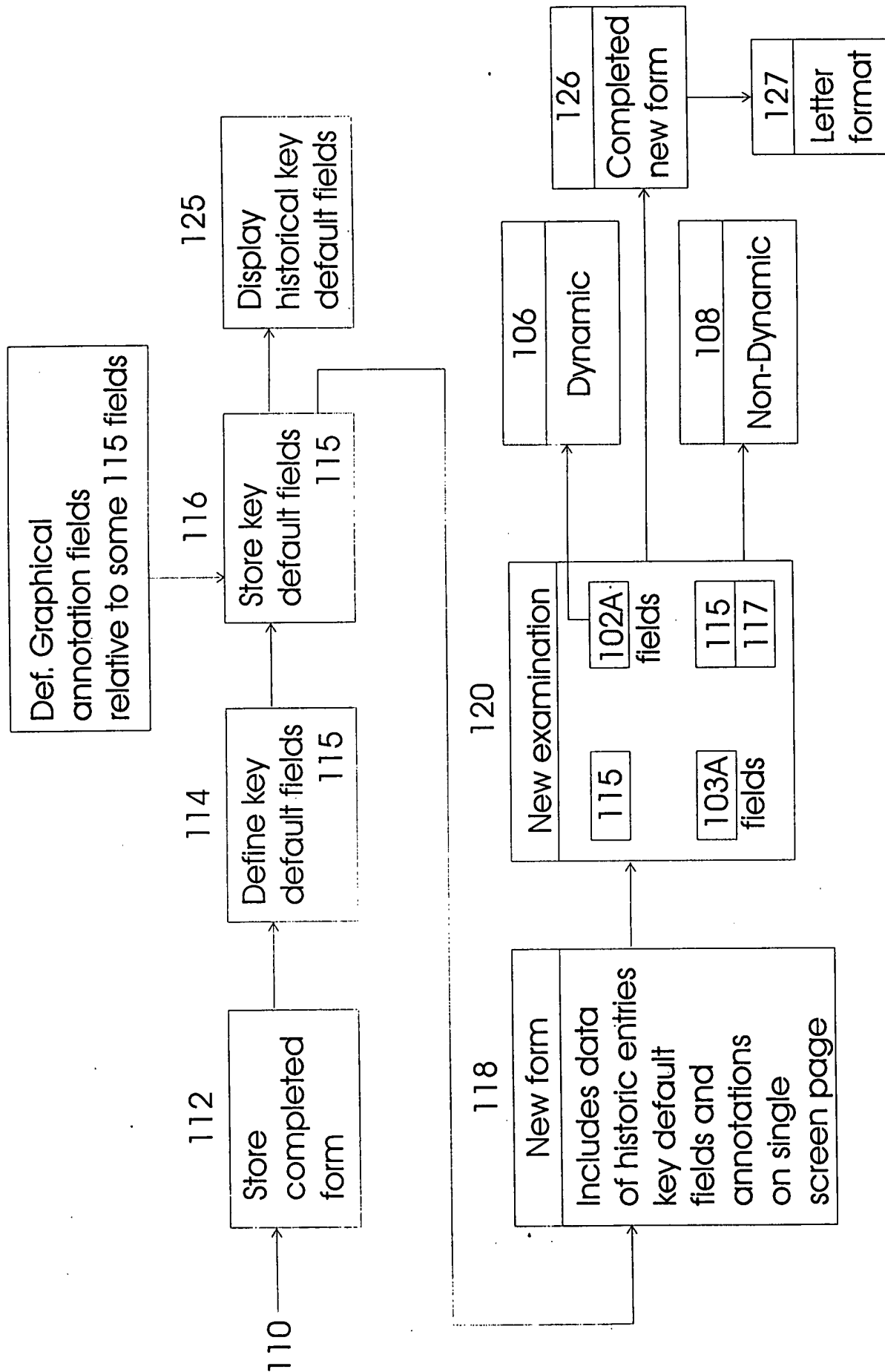

Fig. 2

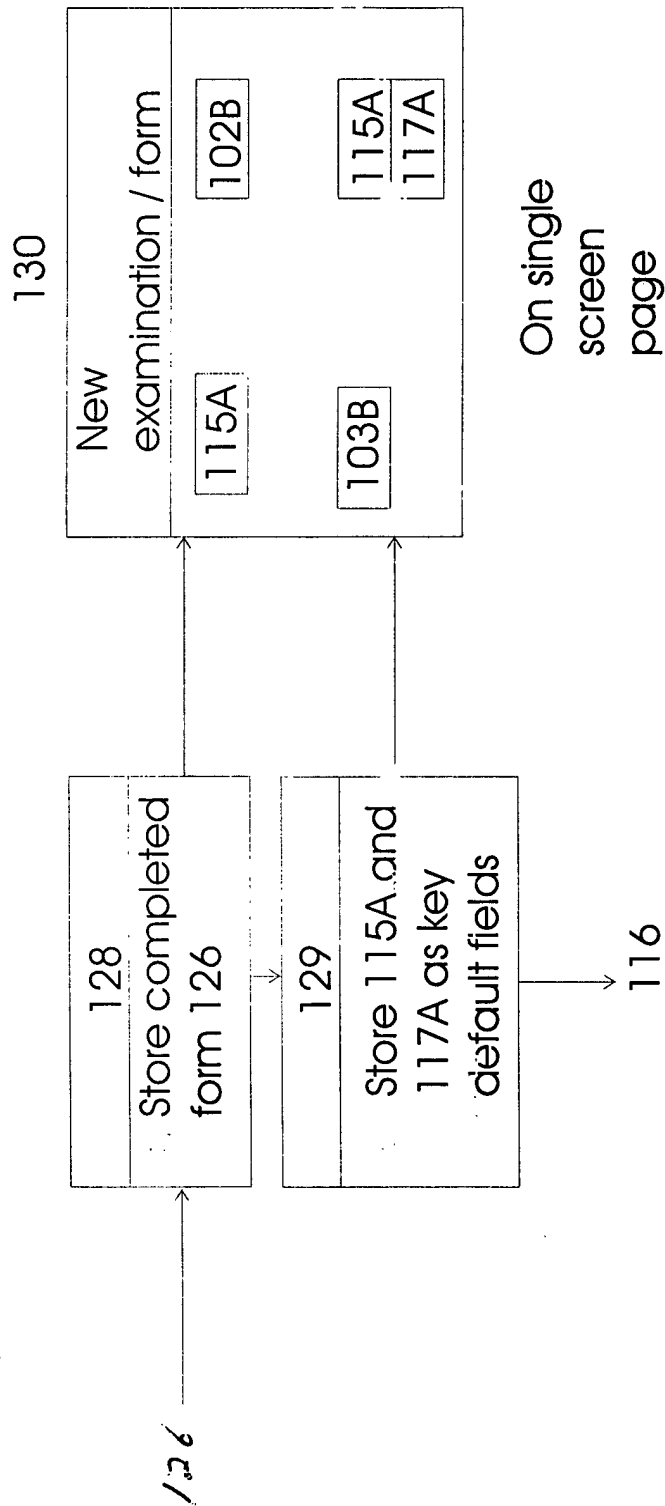

Fig. 3

Smith, Bill Aprilin Kovacalme ASA 01/05/1958 01/04/1997 55		Glasses reached: OD 2 day C/O blurred vision reading made worse after several min. Blurred vision: OS 3 months which is intermittent described as moderate Betagan 0.5% OS bid OS bid 4. Iopidine 0.5% OS bid OS.	
No past history of any medical disease.		Oriented X 3, normal mood and affect.	
Patient does not relate any problems.		Nonemaker	
No significant history of disease.		Full range of vision Full range of vision	
Normal ocular adnexa Quiet without sign of inflammation. Clear. Deep and clear. Normal. Clear.		The disc has normal physiologic cupping. The posterior retina appears normal. The retinal vessels appear normal. Normal color and pigment pattern. Normal appearance without degeneration. Vitreous is clear.	
OD 11/05/98 OD 23/05/98 OD 24/05/98 OD 25/05/98		373.00 Biephantilis 362.70 Radial Dystrophy	

101

[illegible]

Date of Birth: 01/05/1998 Date of Exam: 01/04/1997		Patient Name: Sull, Lee Referring Physician: Aplein Novacaine ASA																					
Chief Complaint: Blurred vision; OS 3 months which is intermittent described as moderate Blurred vision; OS 3 months which is intermittent described as moderate		History of Present Illness: Blurred vision; OS 3 months which is intermittent described as moderate Blurred vision; OS 3 months which is intermittent described as moderate																					
Past Medical History: No past history of any medical disease. No past history of any medical disease.		Social History: Patient does not relate any problems. Patient does not relate any problems.																					
Family History: No significant history of disease. No significant history of disease.		Review of Systems: No significant history of disease. No significant history of disease.																					
Physical Examination: <table border="1"> <tr> <th>System</th> <th>Findings</th> </tr> <tr> <td>Visual</td> <td>Visual acuity: 100% (OD), 100% (OS)</td> </tr> <tr> <td>Refraction</td> <td>Refractive error: -1.75 (OD), -1.75 (OS)</td> </tr> <tr> <td>Visual field</td> <td>Visual field: Normal (OD), Normal (OS)</td> </tr> <tr> <td>Visual evoked potentials</td> <td>Visual evoked potentials: Normal (OD), Normal (OS)</td> </tr> </table>		System	Findings	Visual	Visual acuity: 100% (OD), 100% (OS)	Refraction	Refractive error: -1.75 (OD), -1.75 (OS)	Visual field	Visual field: Normal (OD), Normal (OS)	Visual evoked potentials	Visual evoked potentials: Normal (OD), Normal (OS)	Physical Examination: <table border="1"> <tr> <th>System</th> <th>Findings</th> </tr> <tr> <td>Visual</td> <td>Visual acuity: 100% (OD), 100% (OS)</td> </tr> <tr> <td>Refraction</td> <td>Refractive error: -1.75 (OD), -1.75 (OS)</td> </tr> <tr> <td>Visual field</td> <td>Visual field: Normal (OD), Normal (OS)</td> </tr> <tr> <td>Visual evoked potentials</td> <td>Visual evoked potentials: Normal (OD), Normal (OS)</td> </tr> </table>		System	Findings	Visual	Visual acuity: 100% (OD), 100% (OS)	Refraction	Refractive error: -1.75 (OD), -1.75 (OS)	Visual field	Visual field: Normal (OD), Normal (OS)	Visual evoked potentials	Visual evoked potentials: Normal (OD), Normal (OS)
System	Findings																						
Visual	Visual acuity: 100% (OD), 100% (OS)																						
Refraction	Refractive error: -1.75 (OD), -1.75 (OS)																						
Visual field	Visual field: Normal (OD), Normal (OS)																						
Visual evoked potentials	Visual evoked potentials: Normal (OD), Normal (OS)																						
System	Findings																						
Visual	Visual acuity: 100% (OD), 100% (OS)																						
Refraction	Refractive error: -1.75 (OD), -1.75 (OS)																						
Visual field	Visual field: Normal (OD), Normal (OS)																						
Visual evoked potentials	Visual evoked potentials: Normal (OD), Normal (OS)																						
Diagnosis: 107 106.1		Treatment:																					
Follow-up:		Follow-up:																					

תפיל

[illegible]

101

[illegible]

103.2

101

FIG. 7

Skill, Lee	Gas Perm	Blue
Aptlin Novacaine ASA	0.11 mm	7.62 mm
CA: OS since 1901.	-1.25	2-12
No past history of any medical disease		
Patient does not relate any problems		
No significant history of disease.		
Normal ocular adnexa	-1.25	-1.50
Quiet without sign of inflammation.		
Clear.		
Deep and clear.		
Normal.		
Clear.		
OD 11/05 23 To OD 4/05 41		
OT 07:22AM		

Smith, Bill No terminal allergies No past ocular history of eye disease. No past history of any medical diseases. Patient does not retain any problems. No significant history of disease.		Date: 01/11/98 Physician: [Signature] 117.1 Light Breeding. Infected.		102.1 102.2 103.1 103.2	
OD 		OS 		102.1 102.2 103.1 103.2	
OD The disc has normal physiologic cupping. The posterior retina appears normal. The retinal vessels appear normal. Normal color and pigment pattern. Normal appearance without degeneration. Vitreous is clear.		OS The disc has normal physiologic cupping. The posterior retina appears normal. The retinal vessels appear normal. Normal color and pigment pattern. Normal appearance without degeneration. Vitreous is clear.		102.1 102.2 103.1 103.2	

FIG. 9